Cerebral Contusions

Last Updated: March 27, 2020

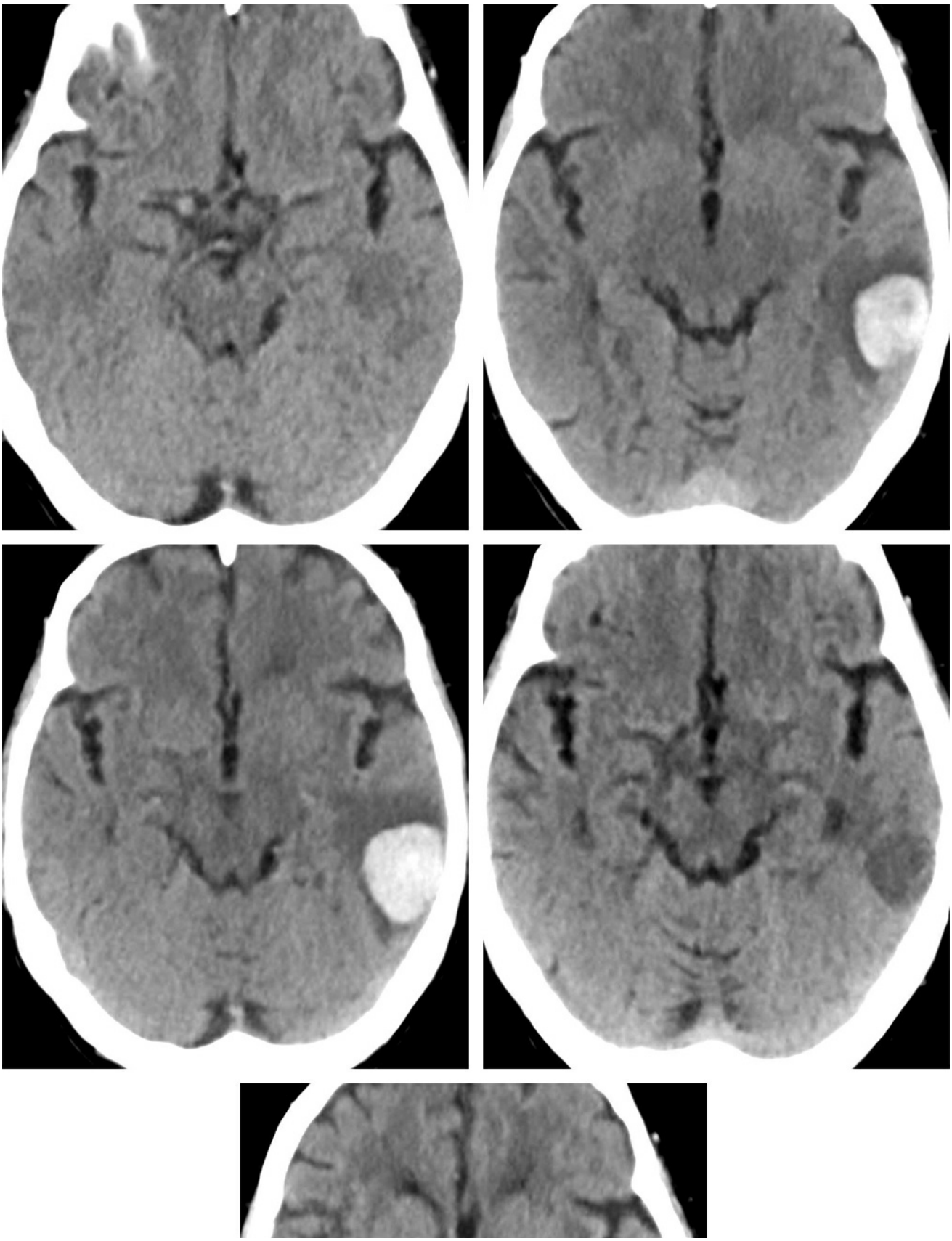

- Differential for cerebral contusion
    - Infarct with hemorrhagic transformation
    - Venous sinus thrombosis
    - Cerebritis
    - Low-grade neoplasm
    - Transient post-ictal changes

For more information, please see the corresponding chapter in Radiopaedia.

Contributor: Priya Rajagopalan, MD

DOI: https://doi.org/10.18791/nsatlas.v1.03.04.02.07